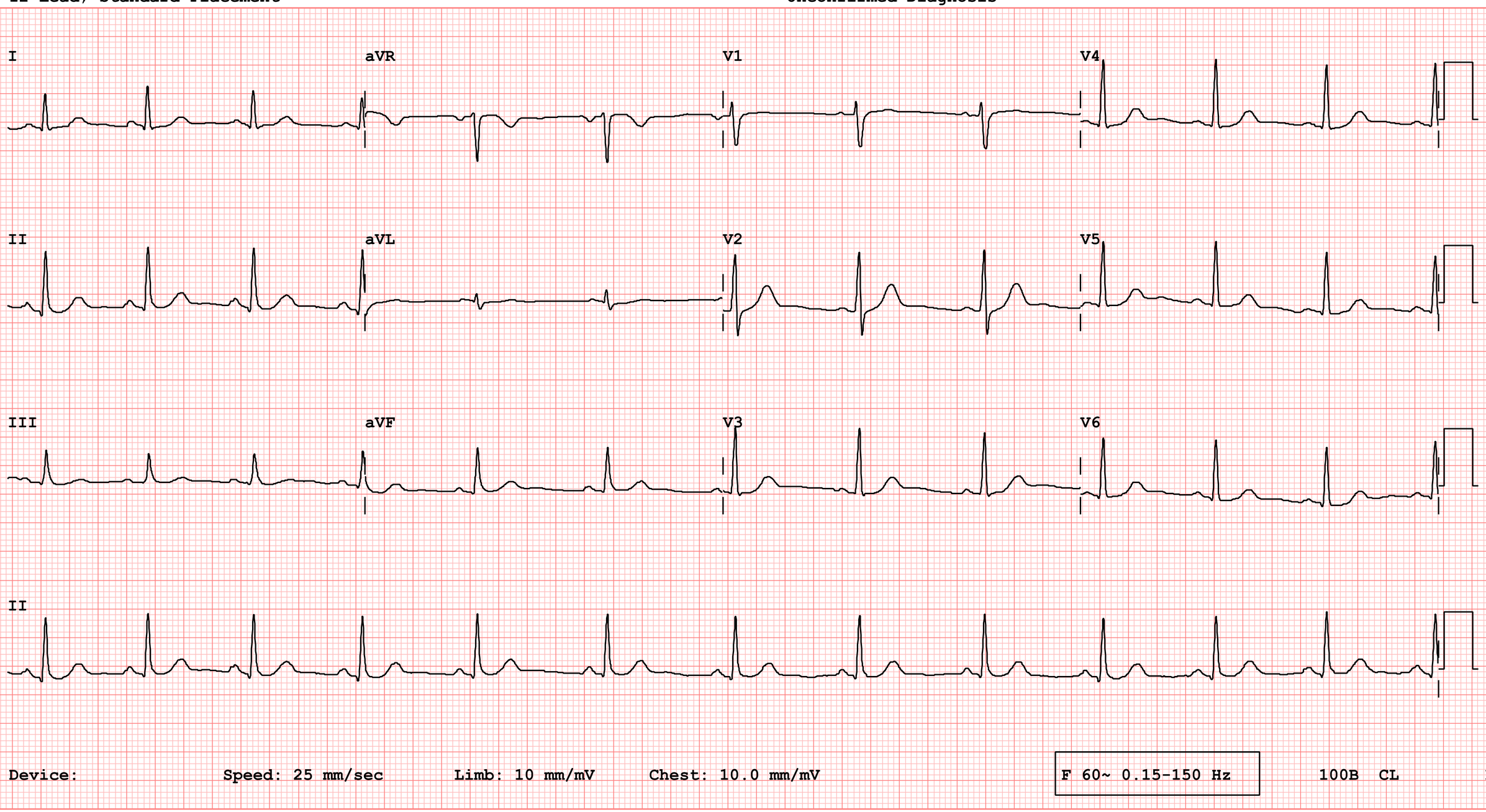
BANOTHU KIRANKUMAR 05/08/2022 12:32:43

49 Years Male SRINIVASA HEART CENTRE,HNK,WGL.

Rate	74	. SINUS RHYTHM	normal P axis, V-rate 50- 99
RR	811	. ABNORMAL R-WAVE PROGRESSION, EARLY TRANSITION	QRS area>0 in V2
PR	128	. BASELINE WANDER IN LEAD(S) V5,V6	
QRSD	94		
QT	374		
QTcB	415		
QTcF	401		
--AXIS--			
P	48		
QRS	65		
T	52		

- OTHERWISE NORMAL ECG -

12 Lead; Standard Placement Unconfirmed Diagnosis



Device: Speed: 25 mm/sec Limb: 10 mm/mV Chest: 10.0 mm/mV F 60~ 0.15-150 Hz 100B CL P?